I°SOCWEBINAR

Organizzato dal Consiglio direttivo SOC Responsabile scientifico Dr. O. Caparello

GESTIONE DELL'AFACHIA

27 - 28 maggio 2021 • ore 19.00

PARTECIPA E COLLEGATI AL SEGUENTE LINK:

PROGRAMMA SCIENTIFICO

- Presentazione del corso Prof. Giovanni Scorcia
- Clinica dell'afachia Prof. G. Giannaccare
- Diagnostica strumentale Dr. A. Lucente
- Presentazione 3 casi clinici (videoregistrazioni):
 - Fissazione intrasclerale suturless Dr. O. Caparello
 - Impianto lente di Carlavale Prof. V. Scorcia
 - Enclavazione iridea Dott. A. Mancini
- Panel con domande e risposte

Aspettando il XX congresso SOC Cetraro (CS) Grand Hotel San Michele, 1-2 Ottobre 2021



SEGRETERIA ORGANIZZATIVA E PROVIDER ECM Sed i Rom Vu Tio Livo, 100 - 0013 Roma Sed el Rom Vu Tio Livo, 100 - 0013 Roma Sed el Rom Vu Tio Livo, 100 - 0013 Roma

Anterior Segment Imaging



www.amedeolucente.it

Anterior Segment devices

- UBM system (Paradigm Medical Industries, Salt Lake City, UT) uses a 30-MHz/100-MHz transducer axial resolution of 25 um, lateral resolution of 50 um, tissue penetration of 5 um

- Optical Coherence Tomography (OCT) first appeared in 1991 for imaging the posterior segment of the eye, and 3 years later, first anterior segment-OCT (AS-OCT) high-resolution cross-sectional images of the anterior eye segment.

AS-OCT v/s UBM axial resolution: 18um versus 25um in 50MHz UBM

- Scheimpflug Photography. The Pentcam (Oculus, Lynnwood, A) rotating Scheimpflug camera to provide a 3-dimensional image of the anterior segment of the eye.

Masurements anterior chamber depth, volume, corneal thickness, lens thickness. Not provide detailed information of the angle recess because of light-scattering and has limited application in documenting angle closure. Pentacam[®] AXL axial length measurement accurate IOL calculations.

- **EyeCam** (Clarity Medical Systems, Pleasanton, CA) was originally designed to obtain wide-field photographs of the retina in pediatric cases. This technique is its ability to visualize the angle in its entirety, compared with UBM and AS-OCT that provide only cross-sectional views

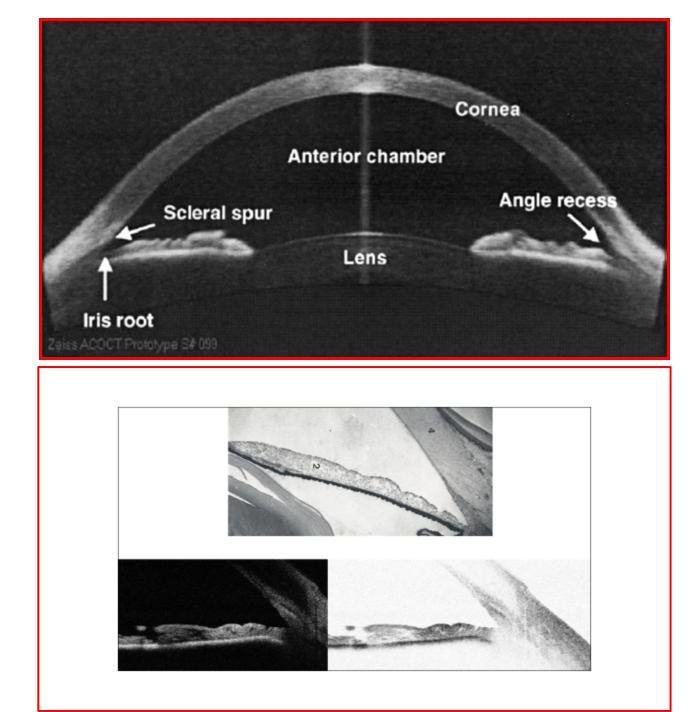

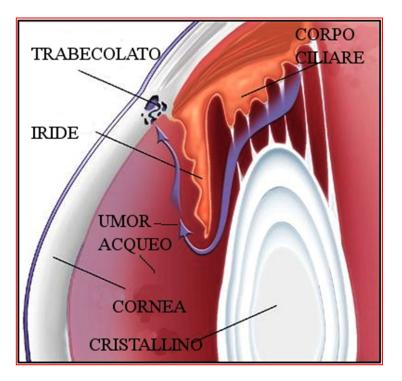

R.N. Shaffer 1960

- 0 = 0° Angolo chiuso
- 1 = < 10° Angolo molto stretto
- 2 = 20° Angolo stretto
- 3 = > 20° < 35° Angolo aperto
- 4 = > 35° < 45° Angolo molto aperto

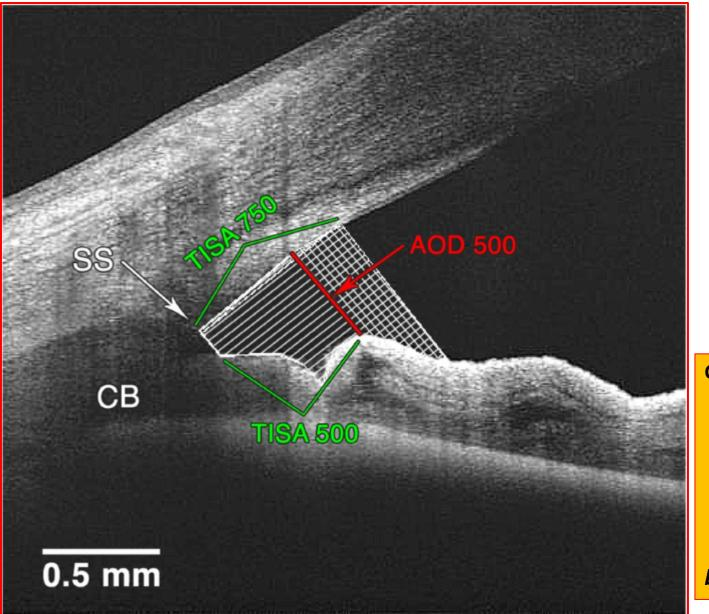

AOD 500, TISA 500 and TISA 750 measurements on AS-OCT image of anterior chamber angle

TISA Trabecular Iris Space Area

Angle Opening Distance (AOD 500)Distance from the point on the cornea (which was500 μm from the scleral spur) to a perpendicularpoint on the irisby Pavlin et al.

Cut-off value for indicating occludable angles in AS-OCT:

≤10° 191 μm for AOD 500 0.11 mm² for TISA 500 0.17 mm² for TISA 750 by Radhakrishnan et al.

Afachia e pseudoafachia

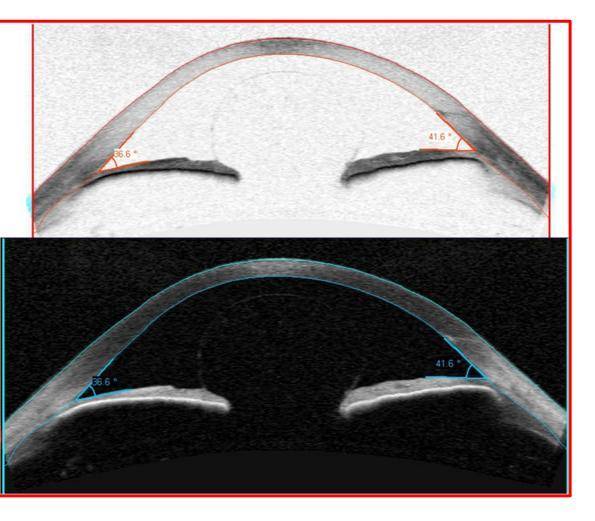

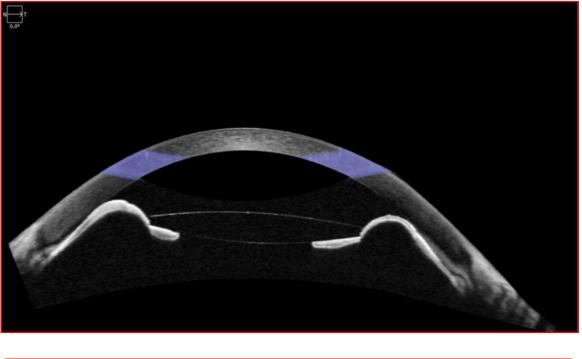

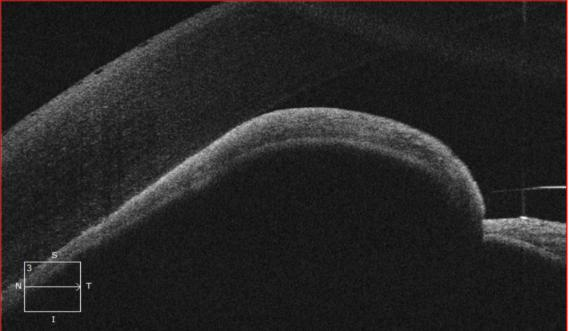

Anterior-segment OCT systems are categorized by wavelength of light sources

- Systems converted from a retinal scanner using 830 nm: Optovue RTvue, Optovue iVue, Zeiss Cirrus, Heidelberg Spectralis
- Systems SS-OCT using 1050nm: Topcon Triton DRI Plus, Plex Elite Zeiss
- Systems using 1310nm: Zeiss Visante Omni, Heidelberg SL-OCT, Heidelberg Anterion, Tomey CASIA 2

- A shorter wavelength system 830 nm, near infrared system provides a higher axial resolution, but its imaging depth is limited
- A longer wavelength system 1050/1310 nm provides deeper penetration, strongly absorbed by water in ocular media

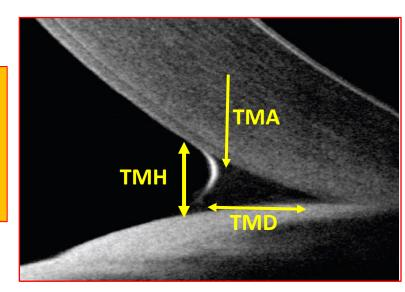

TMH Tear Meniscus Height TMD Tear Meniscus Depth TMA Tear Meniscus Area

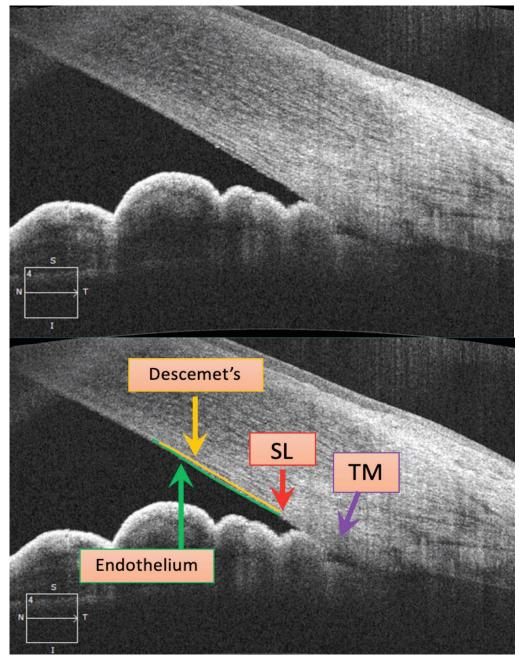

Cirrus HD-OCT in the five-line raster imaging mode. Original image (A) and image labeled with anatomic landmarks (B). Abbreviation: SL, Schwalbe line; TM, trabecular meshwork.

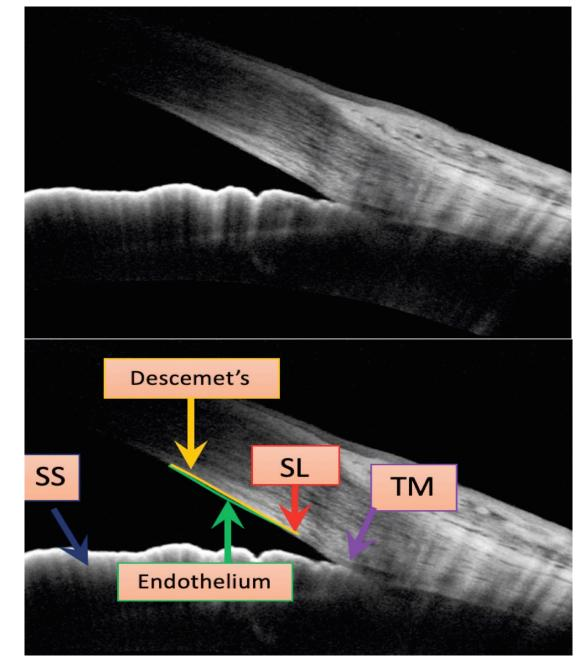

Spectralis (Heidelberg Engineering) with an add-on anterior segment lens (Heidelberg Engineering). Original image (A) and image labeled with anatomic landmarks (B).

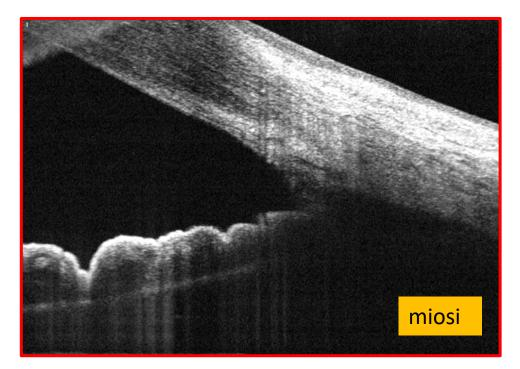

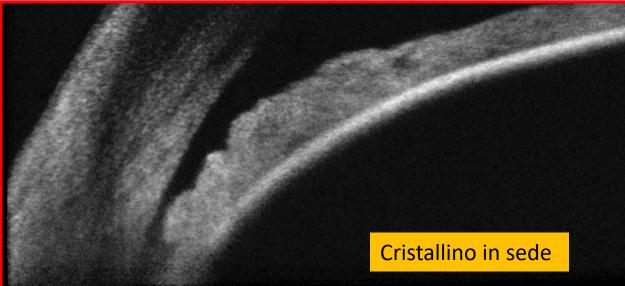

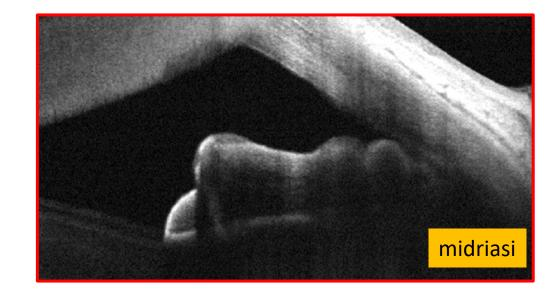

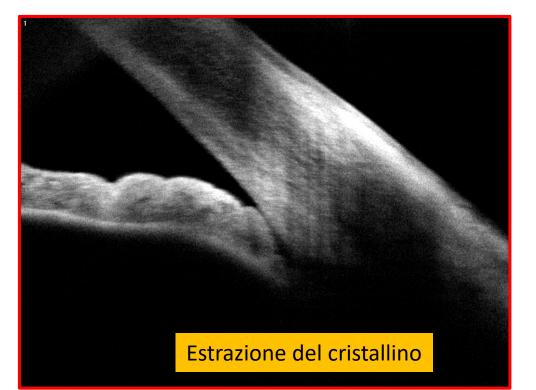

Heidelberg Engineering SPECTRALIS ASM Module versus Anterion 830nm v/s 1300nm

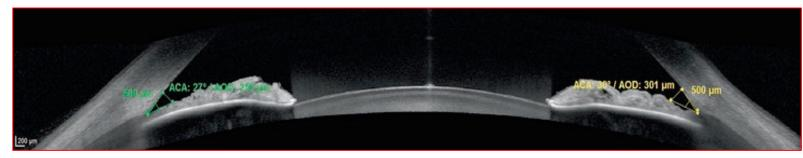

SD-OCT 830 nm

The SPECTRALIS Anterior Segment Module (ASM) is an add-on lens, accompanied by a software package that can be added to the SPECTRALIS SD-OCT device



SS-OCT technology at 1300 nm delivers high-resolution images of the anterior segment along a large image depth, at a fast acquisition speed

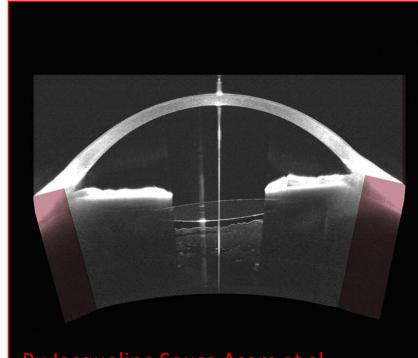

By Jacqueline Sousa Asam et al

ANTERION Metrics App. Dense cataract OCT image

ANTERION Metrics App. Posterior chamber intraocular lens after cataract surgery with anterior vitreous visualization

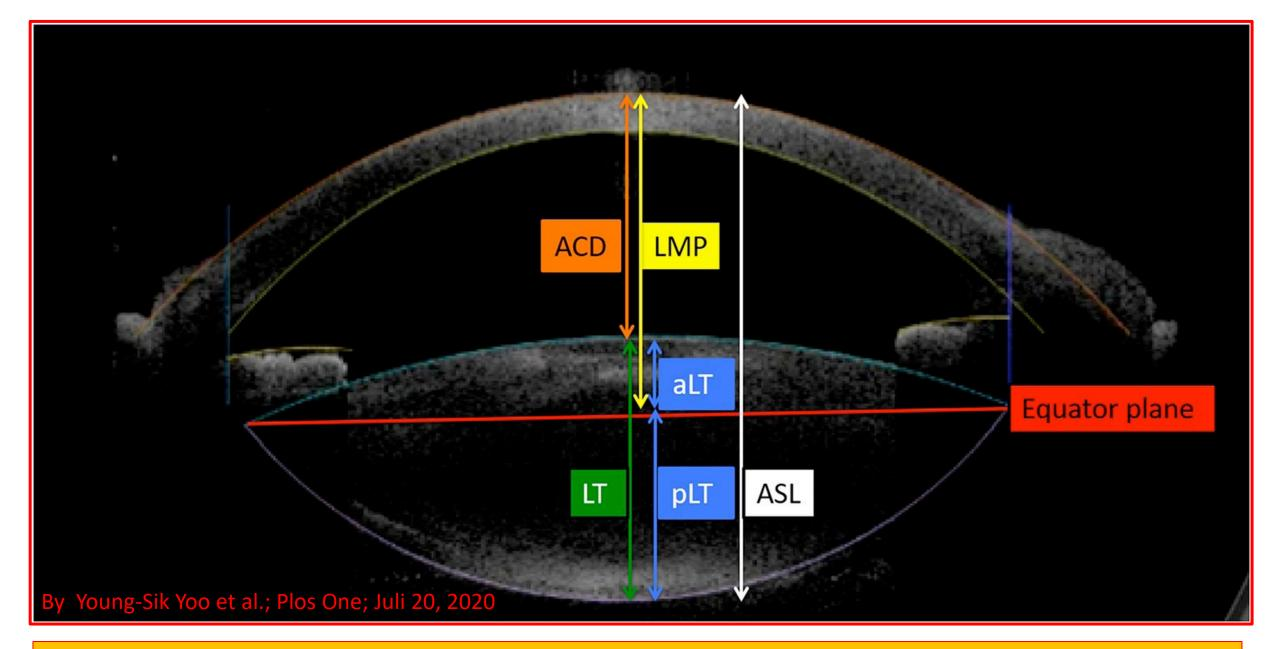

LMP Lens Meridien Parameter: ASL Anterion Segment Lens; LT Lens Thichness (aLT anterior part /pLT posterior part) Catalys TM Precision Laser System Johnson & Johnson

Thank you for your kind attention!



www.amedeolucente.it

SS OCT 1300/1310 nm



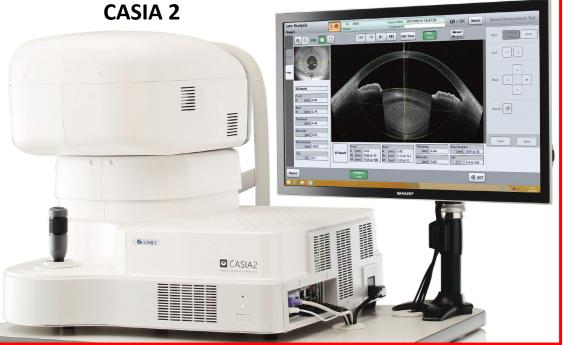

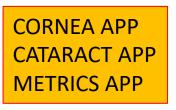

Testing application for Cataract / Glaucoma / Cornea Surgery Glaucoma angle analysis (360°) Advanced imaging with high resolution and deep scanning depth (13 mm) Very fast scanning speed (50.000 A-scan/sec) Corneal topography + IOL choice & calculation Lens shape analysis & trend analysis Phakic IOL simulation

Toric intraocular lens calculation is based on measurements of the anterior surface of the cornea. More recently, estimation algorithms have been introduced for the posterior surface of the cornea, depending on the steep axis of the astigmatism on the anterior surface of the cornea